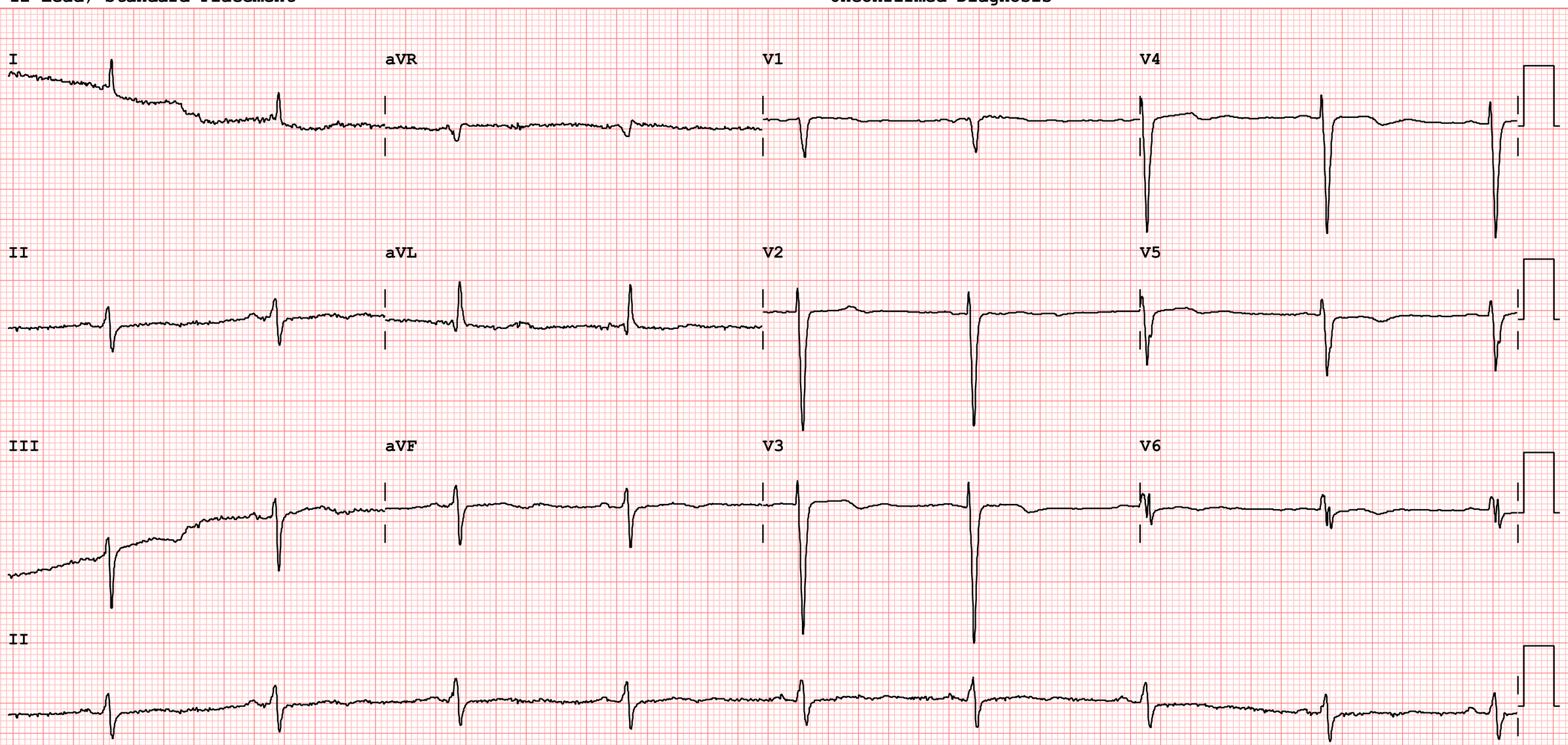
BOINI MALLAKKA 16/06/2021 17:33:56

68 Years Female SRINIVASA HEART CENTRE,HNK,WGL.

Rate	52	. SINUS RHYTHM.....normal P axis, V-rate 50- 99
RR	1154	. ABNORMAL R-WAVE PROGRESSION, LATE TRANSITION.....QRS area<0 in V5/V6
PR	163	. LEFT VENTRICULAR HYPERTROPHY.....multiple LVH criteria
QRSD	96	. BORDERLINE T ABNORMALITIES, DIFFUSE LEADS.....T flat/neg
QT	691	. PROLONGED QT INTERVAL.....QTc >500mS
QTcB	643	. BASELINE WANDER IN LEAD(S) I,III,aVL
QTcF	659	
--AXIS--		
P	76	
QRS	-40	
T	-58	

- ABNORMAL ECG -

12 Lead; Standard Placement Unconfirmed Diagnosis



Device: Speed: 25 mm/sec Limb: 10 mm/mV Chest: 10.0 mm/mV F 60~ 0.15-150 Hz 100B CL P?